JPR

Journal of Pediatrics Review Mazandaran University of Medical Sciences



Reducible appendiceal intussusception: A case report and review the literatures

Abdulrasool Alaee^{1*}

¹Department of Radiology, Faculty of Medicine, Mazandaran University of Medical Sciences, Sari, Iran

ARTICLE INFO	ABSTI
Article type: Case and Review Article history: Received: 19 Sep 2012 Revised: 19 Dec 2012 Accepted: 12Jan 2013	Append childho the bari
<i>Keywords:</i> Appendix, Intussusception,	

ABSTRACT

Appendiceal intussusception is a very rare cause of abdominal colic in hildhood. This paper reports a reducible appendiceal intussusception in he barium enema in a girl and reviews articles in PubMed.

http://jpr.mazums.ac.ir

Introduction

Barium reduction

Appendiceal intussusception is a rare condition which has been diagnosed in case reports.^{1,2,} ³The incidence appendiceal rate of intussusception is 0.01% in 11000 human appendix specimens.^{1, 2} This condition primarily children.^{2,3} occurs in In most cases. intussusception is limited to appendix but in conditions cecocolic or ileocolic some intussusception may occur.⁴A variety of underlying anatomical and physiopathological causes as lead point are described. ²⁻⁹So far, several forms of clinical presentations and classifications have been reported.^{2, 3} Diagnosis of appendiceal intussusception is by ultrasound,

barium enema, CT scan and colonoscopy ^{2, 10-13} and the main routes of treatment are hydrostatic reduction and surgery. A complete review of appendiceal intussusceptions of childrens in pubmed also was performed. The age, sex , presentation, treatment and pathology were reviewed on childrens.¹⁴⁻²⁵

Case presentation

Case report

A four-year old girl referred to our hospital with a history of one week abdominal pain, intermittent nausea, agitation, vomiting and

* Corresponding author: Abdulrasool Alaee, MD., Assistant professor of radiology

Mailing address: Department of Radiology, Bou Ali Sina Hospital, Pasdaran Boulevard, Sari, Iran

TEL: 0098 9111515116

Email: ar_alaee@yahoo.com

diarrhea. The patient had watery voluminous diarrhea without blood and mucous 2-3 times/day. Later, also abdominal distention with no passage of gas and defecation occurred. She was the first child of her family. There was no history of prior diseases, and surgery. The child weighed 12 kg, her heart rate was 100\bpm, and blood pressure was 100/60. Oropharyngeal, cardiovascular and pulmonary examinations were normal. The results of haematological and stool examinations were also normal and fecal occult blood was negative. The patient appeared to be in distress with abdominal tenderness, mild distention and hyperactive bowel sounds. The complete blood count and cell differential were normal. Plain abdominal x-ray showed multiple dilated gas - filled proximal bowel. Ultrasound demonstrated thickened base of appendix with target lesion. Barium enema revealed typical Coil - Spring pattern in Cecal caput with invagination of appendiceal base and filling defect in appendiceal lumen (Figure 1).

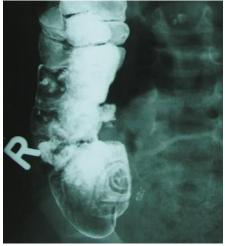

Figure 1.Barium enema reveals characteristic cecal coil-spring sign with invagination of appendiceal base and filling defects in appendiceal lumen.

Appendiceal intussusception was reduced. The patient was followed and by resolving the symptoms (after four days) she was discharged. She was not improvement of symptoms after one year follow up.

Results

The age, sex, clinical findings, diagnostic imaging, treatment and pathology were evaluated at case reports. The patient age varies from 2month to 15 years with average age of 6.9 years (table-1).

Male patients (71.4 %) more affected than female patients (29.6 %)(Table2).

The most clinical findings were abdominal pain (90%) (Table3).

The most of case reports were diagnosed at preoperative imaging procedures (83 %).The most common pathologic finding was inflammation (42%)(Table-4).

Appendectomy was performed in most of the case reports. Surgical Procedures are open (mostly) or laparoscopic .Partial colectomy also wereachieved at patient in appendiceal intussusception without reduction or relapse.

Discussion

Appendiceal intussusception is very uncommon^{1,2} which is seen more in the first two decades of life.²⁶ The first case of appendiceal intussusception was reported in 1858.

Half of pediatric cases occur in children less than 10 years of age and the boy/ girl ratio occurrence is 4-5/1. Intussusception of the appendix probably occurs by the same mechanism and pathogenesis as intussusception elsewhere. Appendiceal intussusception mostly simple (primary) form intussusceptions of appendicular mucosa (ie, only spontaneously invagination of appendix into cecum) in some instances might be associated with secondary cecocolic or ileo colic intussusception.^{1, 26, 27} Primary type occure by either partial and complete invagination of the appendix into itself.

Author	G	Age	Time of onset	Clinical findings	Diagnostic procedure	Treatment	pathology	year
Dunavant	М	8mo	6d.	Hematochezia Inversion of appendix with anal protrusion	^a AI	Surgical reduction Appendectomy	-	1950
Atkinson	F	2.5y	1mo.	Cramp/constipation ^b RLQ tenderness	[°] BE: AI without reduction	Appendectomy	Lymphoid Hyperplasia	1976
"	F	4.5yr.	3wk	Cramping /vomiting	^e US: Soft tissue/mass in RLQ BE: AI without Appendix filling	Right hemicolectomy inverted Appendix	"	1976
Kleinman	М	15yr	4wk	Cramping/ RLQ tenderness	^d SBT: Filling defect in cecum BE: Reduction with Appendix filling	Ba.reduction	-	1979
Casteel	F	14yr	-	Recurrent /abdominal pain/ vomiting	BE: Spiral shell sign (AI)	Appendectomy	-	1986
Bailey	М	7yr	-	Recurrent abdominal pain	Colonoscopy Inverted appendix	Polypectomy Appendectomy	Jvvenile cecal polyp	1987
Ekert.	М	5yr	-	RLQ pain	US: Target sign in RLQ	Appendectomy Ileocolic resection (After relapse) 2yr.	CF	1998
Galatioto	F	27m	-	RLQ pain	US: Target sign in RLQ	Laparoscopic Reduction	-	1999
Pumberger	М	4yr	3wk	Colicky /RLQ mass RLQ Tenderness	US: RLQ multicentric Ring sign ^f WSCM enema reduction (AI)	Appendectomy after recurrence	Chronic inflammation	2000
Pumberger		5yr	2dy	Pain/ Hematochczia	US: Target sign Wscmeneua No reduction(AI)	Appendectomy	Chronic inflammation	2000
Gupta	М	9yr	1mo	Hematochezia	Colonoscopy /AI	Appendectomy Partial cecectomy	Resolving infectious process	2000
Attard	М	5yr	1wk	Abdominal pain /vomiting Constipation/ RLQ Tenderness	AXR : Fecal impaction BE: AI reduction colonoscopy: inverted appendix	Ileocecal resection	CF	2000
Koumanidou	М	бyr	1wk	RLQ pain /Nausea/ vomiting	US: Donut – Like mass in RLQ BE: Coilspring /nonfilling appendix	Appendectomy	Lymphoid Hyperplasia	2000
Koumanidou	М	5yr	5dy	RLQ pain /Diarrhea / RLQ Tenderness	AXR: Normal US:Donut Like mass in RLQ BE: Coilspring	Appendectomy	Lymphoid Hyperplasia	2000
Koumanidou	М	5yr	7wk	Periumblical pain/ RLQ tenderness	AXR: Normal US:Donut Like mass in RLQ BE: AI	Appendectomy	Lymphoid Hyperplasia	2000

Table1: case reports of appendiceal intussusceptions in children

Author	G	Age	onset	Clinical findings	Diagnostic procedure	Treatment	pathology	year
Koumanidou	F	7yr	3dy	Abdominal pain /Nausea/	AXR-Bowel obstruction	Appendectomy	Maltoma	2005
				Vomiting/ RLQ temderness	US: Donut Like mass in RLQ			
					Ba – Reduction			
Karabulut	Μ	8yr	24hr	Abdominal pain /Nausea/	AXR-Normal	Appendectomy	Maltoma	2005
				Vomiting/ RLQ temderness /RLQ	US: AI			
				tenderness RLQ mass	Ba – AI irreducable			
Ram	Μ	6yr	8wk	Periumblical pain/ Constipation/	US: No mass colonoscopy: mass	Diathermy (with/relapse)	CF(inverted	2005
				vomiting/ Hematochezia /RLQ		Right hemicolectomy	appendix)	
				mass				
Luzier	Μ	8yr	1wk	Periumblical pain/ Constipation/	US: Donut like mass in RLQ	Laparoscopic	-	2006
				vomiting/		Appendectomy Distal		
				RLQ mass		cecectomy		
Baeza-	F	2mo	-	Sever RLQ pain	US: RLQ mass	Appendectomy	Appendix	2006
Herrea				~ / > / =			torsion	
Lipskar	Μ	6yr	1dy	Cramp/ RLQ pain/ Tenderness/	Us: AI	Appendectomy partial	Lymphoid	2008
				Nausea/ Vomiting	CT: RLQ mass	cecectomy (After	Hyperplasia	
N 11						recurrence)	T 1 1 1	•
Dasilva	Μ	2yr	2dy	Colicky/ RLQ tenderness	US: Onion like in RLQ	Appendectomy	Lymphoid	2008
					^g CDUS: Hyperemia in bowel	cocostomy	Hyperplasia	
			0.1		CT: onion pattern in RLQ		D 11.1	2000
Alehossein	Μ	7yr	2wk	Abdominal pain / vomiting	AXR- normal US – Multi layered sign	-	Fecalith	2009
				/obstipation/ RLQ tenderness	US- Guided saline enema Reduce BE-		appendix	
XX 7	м	10	10.1	Decimal line in /	Non filling appendix	A	D 1'44	2010
Wang	М	10yr	10dy	Periumblical pain/	AXR: RLQ mass	Appendectomy	Burkitt's	2010
Classes	м	20	1.1	Periumblical tenderness	US: Swellenappedeix/AI	A	Lymphoma	2011
Chang	М	30mo	1dy	Fever/ vomiting/ RLQ mass/ RLQ tenderness	Air contrast enema Reduce AXR:	Appendectomy (After	Appendictis	2011
				RLQ tendemess	Appendicolits US: Target sign/ Appendiculitis	recurrence of AI)	perforation	
Echert	М	12yr	_	RLQ Pain/ Hematochezia	Us: Target sign in RLQ	"	Ulcerative colitis	2012
Epifanio	M		- 15hr	Abdomil pain/ vomiting/ RLQ	US: Target sign in RLQ	"	Lymphoid	2012
Ерпаню	IVI	бyr	1.5111	tenderness	BE: AI reduction Colonoscopy:		Hyperplasia	2012
				tenuerness	polypoid lesion		пурегріазіа	
Alaee	F	4yr	1wk	Abdominal pain/ Nausea agitation/	AXR: Bowel distention	Reduction		2013
AIdee	Ι.	+y1	IWK	vomiting/ Diarrhea	US: Target lesion	Reduction	-	2013
				vonnung/Diannea	BE: coil spring with reduction			
ο ΔI· /			• .		BE: con spring with reduction			1.0

Continued Table1: case reports of appendiceal intussusceptions in children

a. AI: Appendiceal intussusception; b. RLQ: Right Lower quadrant; c. BE: Barium enema; d. SBT: Small Bowel Transit; e. US: Ultrasound; f. WSCM: water soluble Contrast Media; g. CDUS: Color Doppler Ultrasound

Table 2. Demographics of Intussusception of
appendix

Sex	N percentage
Male	20 (71.4%)
Female	8 (28.2%)
Total	28(100%)

Table 3:Clinical findings in Intussusceptionof appendix

11	
Clinical findings	N percentage
Abdominal pain	20 (90%)
Vomiting	13 (46%)
Diarrhea	12 (42%)
Constipation	6 (21%)
RLQ tenderness	5(17%)
Hematochczia	5 (17%)
RLQ mass	2 (17%)

Table 4:Pathology of the appendicealintussusception

1	
Pathology	N(percentage)
Inflammation	12 (42%)
Cystic fibrosis	3 (1%)
Lymphoma	2 (0.7%)
Fecal material	2 (0.7%)
Polyp	1(0.3%)
Ulcerative colitis	1 (0.3%)
Torsion	1 (0.3%)
Total	22 (71%)

The etiology of appendiceal intussusception is mostly idiopathic, but a series of underlying pathophysiologic and anatomic causes are encountered.the 10% cases of appendiceal intussusceptions is a intraluminal mass have lead points such as fecaliths.Anatomical factors are non-fixed mobile appendix, fetal type of cecum with the appendix originating from its tip, narrow, thin mesoappendix, mobile cecum, wide appendicular lumen and funnel – shaped appendix.^{1,2}Idiopathic Appendiceal intussusception also occure with no underlying abnormality of the appendix.Pathophysiological factors are follicular lymphoid hyperplasia, helminthiasis, fecaliths, foreign bodies, enteric infection such as adenovirus, polyps, mucocele, postappendiceal stump, endometriosis, ulcerative colitis, crohn's D, cystic fibrosis, peutz - jeghers syndrome, melanosis coli, and Tumors (adenomas, cystadenomas, carcinoids, 5, 6, 7, 8, papilloma, adenocarcinomas, maltoma). 9, 10, 28, 29, 30, 31, 32 The most common causes of appendiceal intussusceptions in children include fecalith,foreignbody,parasite,lymphoid

hypertrophy and polype. Appendiceal intussusception classified in four types is based the level of appendiceal on invagination(Mcswain classification). In type 1, appendiceal tip is the intussusceptum, and the more proximal portion is the intussuscipiens. In type 2. the base of appendix is the intussusceptum, and the cecum is intussuscipiens. In type 3, the proximal part of the appendix forms the intussusceptum and the distal portion is the intussuscipiens and in type 4, there is a complete inversion of the appendix into the cecum.^{11,12,33}Most reports are partial invagination of the appendix in to the cecum. In case with ileocolic intussusceptions that do not reduce in enema must be rule out appendiceal intussusception.

Clinical presentation of appendiceal intussusception include four types asymptomatic, intussusception, recurrent intermittent right lower quadrant pain with vomiting and melena, and acute appendicitis.¹⁻⁴ Diagnosis of appendiceal intussusception is often difficult. Most appendiceal intussusception are founded at the time of operation of the patients suspected to have appendicitis .Ultrasound is diagnostic imaging few modality of choice.A cases in asymptomatic patients have been incidentally diagnosed by barium enema, colonoscopy, CTcolography and endoscopic sonography. In

Alaee AR

multiple cases appendiceal intussusceptions was mistaken for cecal polyp in colonoscopy. Sonographic examination demonstrated a lead point within a characteristic multiconcentric ring sign, and longitudinal sonograms showed the inverted appendix protruding into the cecal lumen.^{14,18} CT scan is also a modality for diagnosis of appendiceal intussusceptions ^{13,21}. The majority of cases reported in literature were demonstrated in colonoscopic and surgical approaches.³¹ Few cases were managed through laparascopical surgery ^{32,34}. Appendectomy is the treatment of choice unless there is a concern for a neoplasm .appendiceal intussusception may be reducible in cases without lead point. An intussuscepted appendix may be normal and does not need bowel resection but torsion and perforation of the vermiform appendix can be associated with appendiceal intussusception. 16,24,35,36 Appendectomy is choice treatment of appendiceal intussusception but it may relapse in spite of previous appendectomy. In these cases partial cecectomy also may be curative In this case appendiceal intussusception was recognized by barium enema that shows coil-Spring Sign in cecum with filling defects of appendiceal lumen (Figure). Although surgical removal of appendix is treatment of choice, but in this case hydrostatic reduction of appendiceal intussusception occur.¹⁰Probably filling defects of appendiceal lumen is due to fecaliths.

We recommend diagnostic and therapeutic barium enema in childhood longstanding, persistent abdominal colic, to rule out clinical suspicion of appendiceal intussusception.

Conflict of Interest

None declared.

Funding/Support

None declared.

References

- 1. Honmyo u, shimadaS, Yamamoto S etal. Reversible protruded lesion regarded as idiopathic appendiceal intussusception. Dig. Endosc. 2001; 13,90-93.
- Gupta P,chwals W, Guandalini S. intussusception of the appendix; another poorly recognized cause of rectal bleeding. J ped Gastro enterolNutr. 2000; 30:320-3.
- Karabulut R, Sonmez k, TurkyimazZ,Yilmaz Y, Akyurek N, Basaklar A, Kale N. Mucose – associated lymphoid tissue lymphoma in the appendix, a lead point for intussusception. J of ped surgery. 2005; 40,872-.874.
- Atkinson Go, Gay BB JR, Naffis D. Intussusception of the appendix in children. AmJRoentgenol. 1976; 126:1164-8.
- McIntosh JC, Mroczek EC, Balwinc, Mestre J. Intussusception of the appendix in a patient with cystic fibrosis. JpedGastroenterolNutr. 1990; 11: 542-4.
- 6. Yoshikawa A, Kuramato S, Mimura T. a Peutz-Jeghers syndrome manifesting Complete intussusception of the appendix and associated with a focal cancer of the duodenum and a cystadenocarcinoma of the pancreas : Report of a case . Dis colon Rectum 1995; 41:517-21.
- Porter HJ, Padfield LJ, Peresl c, etal. Adenovirus and intranuclear inclusion in appendices in intussusception. JclinPathol. 1993.46: -8.
- Yunise Y, HashidaY.Electron microscopic demonstration of adenovirus in appendix vermiformis in a case of ileocecal intussusception. Ped. 1973; 51:566-70.
- Solomon DJ. Freson M, Price SK. Complete appendicular inversion: the inside-out appendix: An unusual presentation of crohn's disease: A case report and review of the literature. J BelgeRedio. 1991; 74:115-6.
- 10. Jevon GP, Daya D, Qizilbash AH. Intrussusception of the appendix: A report of 4 cases and review of the literature. Arch pathollabmed. 1992/116:960-4.
- 11. Casteels M, Eggermont E, Kerremans R, ponnette E etal. Intussusception of the vermiform appendix: a preoperative diagnosis in an adolescent girl. J pedGastroenterolNutr. 1986; s:156-62.
- 12. Kleinman PK. Intussusception of the appendix: Hydrostatic reduction.AJR. 1980, 134(6): 1268-70.
- Swanger R, Davis S, McBride W, etal.Multimodality imaging of an appendiceal intussusception. PediatrRadiol. 2007 Sep; 37(9):929-32.
- 14. Silva MRC, Pinus J, Ganc AJ, Falleiros G, Garcia RG, Ganc R, et al. Intussuscepção do apêndice cecal; Intussusception of cecal appendix. Einstein (São Paulo). 2008; 6(2):206-8.
- 15. Ekert P, Mougenot JF, de Lagausie P, Gerardin M, Le Bourgeois M, Munck A, et al. Iterative intestinal intussusception and appendiceal mucocele in an infant with mucoviscidosis. Arch Pediatr. 1998 Apr;5(4):400-3.

- Baeza-Herrera C, García-Cabello LM, León-Cruz A, Martínez-Rivera Mde L. Torsion of the vermiform appendix associated with intussusception .Cir Cir. 2006 Sep-Oct;74(5):369-71.
- Wang SM, Huang FC, Wu CH, Ko SF, Lee SY, Hsiao CC. IleocecalBurkitt's Lymphoma Presenting as Ileocolic Intussusception With Appendiceal Invagination and Acute Appendicitis J Formos Med Assoc. 2010 Jun;109(6):476-9.
- Koumanidou C, Vakaki M, Theofanopoulou M, Nikas J, Pitsoulakis G, Kakavakis K. Appendiceal and appendiceal-ileocolic intussusception: sonographic and radiographic evaluation. PediatrRadiol. 2001 Mar;31(3):180-3.
- 19. Attard TM, Askin FB, Cuffari C. J PediatrGastroenterolNutr. Appendiceal inversion as a lead point for ileocolic intussusception in a child with cystic fibrosis. 2000 Sep;31(3):300-2.
- 20. Bailey DJ, Courington KR, Andres JM, Bagwell CE, Hitchcock CL. Cecal polyp and appendiceal intussusception in a child with recurrent abdominal pain: diagnosis by colonoscopy. J PediatrGastroenterolNutr. 1987 Sep-Oct;6(5):818-20.
- 21. Luzier J, Verhey P, Dobos N. Preoperative CT diagnosis of appendiceal intussusception. Am J Roentgenol 2006; 87:325–326.
- 22. Ram AD, Peckham C, Akobeng AK et al (2005) Inverted appendix mistaken for a polyp during colonoscopy and leading to intussusception. J Cyst Fibros 4:203–204
- 23. Galatioto C, Angrisano C, Blois M, Goletti O, Buccianti P, Lorenzetti L, Massimetti M, Palla G, Seccia M, CavinaE.Laparoscopic treatment of appendicocecalintussusceptions.SurgLaparoscEndoscPercutan Tech. 1999 Oct;9(5):362-4.
- 24. Chang TP, Russell SA. Perforated appendicitis and appendicolith in a child presenting as intussusception: a case report. PediatrEmerg Care. 2011 Jul;27(7):635-8.
- 25. Epifanio M, Lima MA, Spolidoro JV, Eloi J, Baldissera M, Lorenzi D. appendiceal intussusceptions. J PediatrGastroenterolNutr. 2012 Dec 18.
- Pumberger W, Hörmann M, PombergerGHallwirth U. Sonographicdiagnosis of intussusception of the appendix vermiformis. J Clin Ultrasound. 2000 Nov-Dec; 28(9):492-6.
- 27. Arenal Vera JJ, Blanco Alvarez JI, Del Villar Negro A, Marcos Rodríguez JL, Lorenzo Fernández Y, Tinoco Carrasco C. Appendicular invagination. Rev EspEnferm Dig. 1993 Aug; 84(2):116-8.
- 28. Eckert K, Radeloff E, Liedgens P. Intussusception of the appendix, A rare cause of acute abdominal pain in childhood.chirurg. 2012 feb; 83(2):172_5
- 29. M. Ashrafi, V. Joshi, M. Zammit, and K. Telford. Intussusception of the appendix secondary to mucinous cystadenoma: A rare cause of abdominal pain. Int J Surg Case Rep. 2011; 2(2): 26-27.

- 30. Chaar CI, Wexelman B, Zuckerman K, Longo W.Intussusception of the appendi x comprehensive. review of the literature. Am J Surg. 2009 Jul;198(1):122-8.
- 31. Salehzadeh A, Scala A, Simson JN. Appendiceal intussusception mistaken for a polyp at colonoscopy: case report and review of literature. Ann r CollSurgEngl. 2010 Sep; 92(6).
- 32. Akbayir N, Yildirim S, Sökmen HM, Kiliç G, Erdem L, Alkim C. Intussusception of vermiform appendix with microscopic melanosis coli: a case report. J Gastroenterol. 2006 Sep; 17(3):233-5.
- 33. AlehosseinM, Alizadeh H, Nahvi H, GhasemiEsfe AR, VaziriBozorg SM. Preoperative sonographic diagnosis of appendiceal intussusception: a case report.jclin ultrasound.2009 Jul-Aug;37(6):363-5.
- 34. Schmidt J.S., Maier D., Raj P., Remine S.G. Laparoscopic Management of Appendiceal Intussusception Associated with Villous Adenocarcinoma. Journal of Laparoendoscopic Surgery. October 1994, 4(5): 369-373.
- 35. Flint R and Wright T. Intussusception of a normal appendix: how to avoid a right hemicolectomy. NZmed Journal. 2003 Apr17; 116(1172):u403.
- 36. Lipskar A, Telem D, Masseaux J, Midulla P, Dolgin S. Failure of appendectomy to resolve appendiceal intussusception.JPediatr Surg. 2008 Aug; 43(8):1554-6.