# **Review Paper:** Congenital Scoliosis: A Current Concepts Review



Farshid Bagheri<sup>1</sup>, Amin Razi<sup>1</sup>, Ali Birjandinejad<sup>1</sup>, Sara Amel Farzad<sup>2</sup>, Mohammad Taghi Peivandi<sup>1\*</sup>, Seyed Reza Habibzade Shojaei<sup>3</sup>

- 1. Department of Orthopaedics, Mashhad University of Medical Sciences, Emdadi Kamyab Hospital, Mashhad, Iran.
- 2. Biotechnology Research Center, School of Pharmacy, Mashhad University of Medical Sciences, Mashhad, Iran.
- 3. Department of Orthopedic Surgeon, Faculty of Medicine, Mashhad University of Medical Sciences, Mashhad, Iran.



citation Bagheri F, Razi A, Birjandinejad A, Amel Farzad S, Peivandi MT, Habibzade Shojaei SR. Congenital Scoliosis: A Current Concepts Review. Journal of Pediatrics Review. 2021; 9(2):127-136. http://dx.doi.org/10.32598/jpr.9.2.876.1

doj http://dx.doi.org/10.32598/jpr.9.2.876.1

# $\odot$ $\odot$

Article info: Received: 11 Feb 2020 First Revision: 15 Mar 2020 Accepted: 08 Aug 2020 Published: 01 April 2021

#### **Key Words:**

Congenital scoliosis, Classifications, Diagnosis, Surgical treatment

# ABSTRACT

**Context:** Congenital scoliosis is a difficult condition for orthopedic surgeons. There are some influencing factors to choose the best treatment option for scoliosis.

**Objectives:** Patients with congenital scoliosis may encounter different anomalies. There exist various surgical techniques with different indications.

**Methods:** Electronic databases, such as Google Scholar, PubMed, and Scopus were searched for congenital scoliosis. Articles published from 1928 to 2020 were searched. A narrative review was conducted by focusing on treatment options.

**Results:** Different methods are presented in the literature that consists of operative and nonoperative approaches. Nonoperative treatment methods are seldom a final choice. They are used to postpone the final surgery. There are different methods of surgeries in the literature; the best treatment strategy concerns the patients' condition and the surgeon's preference.

**Conclusions:** The critical issue in the management of congenital scoliosis is to diagnose these patients' curves before severe progression, i.e. mandatory to achieve desirable results. Usually, a course of nonoperative treatment can be started, but only to postpone the final surgery. The preferred surgical treatment depends on the type of congenital scoliosis and the age of the patient. The treatment of congenital scoliosis should be a multidisciplinary approach due to concomitant morbidity in these patients.

1. Context

iewed from the coronal plane, a healthy spine is straight. Scoliosis term derives from the Greek word "skolios" (crooked, curved), i.e. first established by Galen (130-201 AD) (1). In orthopedics, scoliosis is a structural deformity of the spine defined by a lateral curvature (2). Scoliosis is accompanied by a rotation, i.e. maximally at the apex of the curve. This deformity is diagnosed with a Cobb angle in patients when it occurs or becomes relevant after skeletal maturity (3, 4). The deviation of <10

\* Corresponding Author: **Mohammad Taghi Peivandi, MD. Address:** Department of Orthopaedics, Mashhad University of Medical Sciences, Emdadi Kamyab Hospital, Mashhad, Iran. **Tel:** +98 (915) 3180030 **E-mail:** peivanidimt@mums.ac.ir

.....

degrees is called spinal asymmetry, whereas the deviation of  $\geq$ 10 degrees is called scoliosis (5). Scoliosis prevalence has a wide range from 8.3% to 68% of the population (6-8), with a higher prevalence occurring among older patients (9). Patients with scoliosis are classified broadly as congenital, idiopathic, neuromuscular, and syndrome-related (10). Congenital Scoliosis (CS) occurs due to abnormal growth and the development of the vertebral column during embryogenesis (11, 12), i.e. present at birth. However, because of morphological changes during growth, the deformity may not be apparent until later in childhood (13). In children aged <3 years, it is difficult to differentiate between CS and idiopathic infantile scoliosis (14). The worldwide prevalence of CS is equal to 0.5-1 per 1000 live births (15, 16).

#### Etiology

Understanding the cause of CS is essential for elucidating its pathogenesis. The spine is formed in a process, called somitogenesis. Somitogenesis occurs between the third and fourth weeks of gestation. In this formation, the segments of mesodermal tissue, called somites, are formed in pairs surrounding the eventual spinal cord (16). Somites that are sequentially added to the growing axis establish the characteristic periodic pattern of the spine. The early segmentation stages of the vertebrate of the embryo are displayed by the somitic organization; they also underlie much of the segmental organization of the body, including muscles, nerves, and blood vessels. In the vertebral column, the major component of the paraxial mesoderm is somites that form bilaterally along the nerve cord as a result of primitive/ blastopore streak and tailbud regression during body axis formation (17). CS results from a disruption in somitogenesis as evident from animal models. Additionally, various theories have been proposed to explain congenital vertebral anomalies; e.g., failure to ossify, the osseous metaplasia of annulus fibrosus, or persistent notochord (18).

Both environmental and genetic factors influencing spinal development in lower vertebrates might affect the abnormalities associated with human CS (19). Numerous genes are known to play crucial roles in the development of a normal healthy spine. Genes in the "notch" family, such as Pax1 (20) LFNG, MESP2, HES7, and Delta-Like 3 (DLL3) (21-25) have been reported to regulate the development of vertebral precursors. Defects in human notch genes have been associated with normal vertebral development (26). The TBX6-mediated genes that impact somitogenesis are responsible for CS (27). This condition can be related to genitourinary, cardiac, and spinal system abnormalities (28) as well as some syndromes, like Chiari malformation (29). This is suggested as the 1 in 100 risks of a first-degree relative having a single vertebral malformation and a risk of 1 in 10 for multiple vertebral anomalies in either siblings or children of a patient (16).

#### Classifications

Disease classification systems are created to share a common theme of disease pathologic conditions and provide treatment options for disease states. An ideal disease classification provides a perspective view of a disease state that identifies different severities of the disease state; facilitates communication between health care providers and researchers to assure accuracy and reproducibility in describing the disease state; allows the comparison of different treatment methods, and consequently, allows the creation of accurate treatment recommendation guidelines (30). An ideal CS classification has great significance regarding these aspects. The commonly encountered type is illustrated in Figure 1.

Schwab's classification is focused on the relationship between clinical evaluation and radiological findings; subsequently, it categorizes the apex of the curve, lumbar lordosis, and vertebral body subluxation based on radiological findings (9, 31). The classification of CS based on the 2D images has limitations in clinical usage at present when 3D CT images can be obtained. In 2009, congenital spinal deformity could be mainly classified into 4 types of congenital vertebral abnormalities, as follows: solitary simple, multiple simple, complex, and segmentation failure (32). In 2014, 56 cases of CS were classified in the literature. Besides, the necessity to classify the other cases led to a new classification, consisting of two groups based on the spine dominant deviation in coronal and transverse view; scoliosis due to longitudinal and rotational imbalance (33).

### 2. Diagnosis

#### **Physical examination**

The physical examination of patients with CS should include head to toe, especially the facial features. Neurologic malformations (35% of the patients), congenital heart malformations (25% of the patients), urologic anomalies (20% of the cases), and musculoskeletal anomalies associated with congenital malformations, motor, and sensitive disorders should be checked (34). Tall patients with long fingers and an increased arm span to height ratio should be assessed for other signs

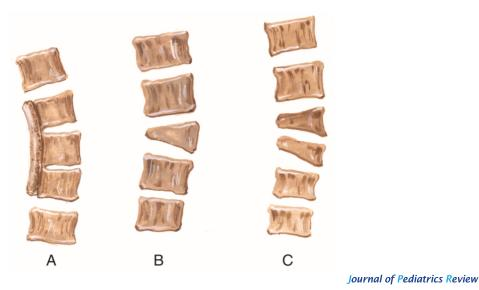

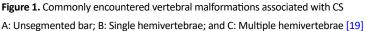

of Marfan syndrome or homocystinuria. The clinical accompaniment of joint and skin hyperlaxity along with scoliosis may require further workup for a connective tissue condition, like Ehlers-Danlos syndrome. Neurological disorders, like Charcot-Marie-Tooth disease or a spinal cord abnormality, like a tumor, may be associated with high-arched or cavus feet (10). The physical examination of patients with CS should also include obvious deformities with truncal imbalance, the abnormalities of the scapula, like Sprengel deformity and pelvic tilt.

The body tends to list away from the main body axis; thus, it may lead to difficulty in ambulation and balance. Moreover, rib cage abnormalities, the asymmetry of the flank or chest, chest excursion, and anomalies need to be evaluated (16). In general, scoliosis is not a simple deformity in the coronal plane but is also a rotational deformity. Scoliotic curves without rotation may be caused by bony tumors, intraspinal pathology, and nerve root irritation (10).

#### Imaging

The best time to observe the details of the vertebral anomalies in radiography is before the development of significant deformity (14). Plain radiographs of standing posterior-anterior aspects represent the usual investigation to evaluate the spontaneous evolution during preoperative bracing and after surgery. This evaluation aims to measure the curves' angle by a different method, such as Cobb's or imaging approaches; it also helps to spatially appreciate the deformity and multiple examinations allow the surgeon to identify curve quantification to compare the results of different treatment methods (34). Diagnostic imaging by X-ray is the gold standard of imaging studies in the diagnosis of congenital bony malformation and the measurement of curve magnitude (16).

Three-dimensional reconstruction preparation with sagittal multiplanar reformatting by CT can be very useful in hemivertebrae assessment to detect posterior vertebral anomaly (16). CT is also useful to determine/ assess fused segments and vertebral instability; it could also improve the prognosis of the scoliotic curvature progression. CT is often applied for preoperative surgical planning in clinical practice (35). According to the CT radiation doses for the patient (36), CT is rarely employed for the clinical follow-up of CS (37).

Magnetic Resonance Imaging (MRI) is unnecessary for most patients with scoliosis; although this is somewhat controversial. In contrast, with idiopathic scoliosis, all patients with CS should preoperatively undergo MRI scans. The imaging of the brainstem to the sacrum by MRI is necessary to exclude the associated conditions of the spine, the craniovertebral junction, and the viscera. A T2w image through the apex of the curve and a T1w image to determine any cord abnormalities are required (38). Finally, CT scans and MRI methods are usually performed in a supine position, which may underestimate spinal curvature and possible dislocations (39).

#### Management

The treatment goals are to stop the progression of the spine deformity while ensuring the continued growth

and development of the spine, thoracic cavity, and lungs (13). However, for these patients, no treatment is optimal during spinal growth (40). In general, non-surgical treatment methods are seldom effective but sometimes are used for the selected cases. Corrective instrumentation in combination with arthrodesis is the best method for achieving the best results (Table 1) (41).

#### **Non-surgical treatment**

The limitations of non-surgical methods are wellknown concerning CS; however, in most cases, conservative treatment aims to avoid spinal surgery. Treating patients with these methods provide a limited effect on the progression of scoliosis; however, it is often needed to help the patient maintain a satisfactory seated position in cases of significant hypotonia and maintain effective chest expansion (42). Casting and bracing are non-surgical approaches for the treatment of patients with CS. Patients with nonprogressive curves should be regularly observed in periods of rapid growth (0-5 & 10-15 years of age).

In this observation, the patient should present highquality radiographs twice a year. In patients with multiple anomalies due to unpredictable prognosis, observation is recommended. Patients with bracing should undergo radiography every 6 months. Some curves progress very slowly; therefore, it is crucial to compare the current radiography with all previous curves, even with the first radiography to detect any progression (43).

#### Casting

A crucial nonsurgical method to delay surgery in scoliosis patients is casting. An increase in implementing casting is observed in the management of scoliosis with the realization of the high complication rate associated with surgical techniques. These casts have windows and should be changed every two months until the best possible correction is obtained (42). Casting can delay surgical treatment for up to 2 years (44). Fletcher et al. claimed that casting can postpone the surgery for up to 64 months (45). They concluded that serial casting is an appropriate alternative treatment in moderate to severe early-onset scoliosis (45).

#### Bracing

Another conservative method of delaying a curve is bracing. This is the oldest treatment for spine scoliosis deformity. This is a complementary method to serial casting in patients who cannot tolerate casting. This approach can also be used as a step down from casting after a satisfactory improvement in the curve with casting (13). Brace application fails to control progression in hemivertebra and unsegmented bar and should not be attempted. There are some different braces (Garches brace, Milwaukee brace, Boston brace, & the Charleston bending brace) available with varying published results (10). Among them, the Garches brace is among the preferred treatment options for very young patients (46). Overall, few patients with CS benefit from bracing.

#### **Surgical treatment**

In general, 75% of congenital curves are progressive; therefore, surgery is the fundamental treatment. The goal of scoliosis surgery is to halt progression or to slow the progression of the curve and correct the deformity in the coronal and sagittal planes. The effect of curve surgery on the normal growth potential of the spine is critical (2). The fusion of the spine for young children should be postponed until the age of 8 to 10 years (14). In older children, even with small curves, i.e. <40°, if the progression has been confirmed, surgical intervention is mandatory. In general, surgical methods can be divided into several surgical procedures, as follows:

#### In situ fusion

In situ fusion is among the safest and reliable surgical treatment approaches for congenital spinal deformities. This operating system does not correct the deformity; however, it is effective in controlling the progression of the curve. Patients with unilateral failure of segmentation, such as a unilateral unsegmented bar with contralateral hemivertebrae (HV) are ideal candidates for in situ fusion (47, 48). Before any significant curve develops, in situ fusion should be accomplished in children. Deformity due to a congenital failure of formation, i.e. <50° in a child with significant growth potential is another ideal indication of this procedure (49).

#### **Growing rods**

The operating systems should not restrict the growth of the trunk and thoracic cavity. According to this, numerous techniques have been developed in which the curved spine is either not fused, or is fused only at the level of anchor placements instead of being fused throughout the curve, like the growing rod technique (50). Akbarnia (2005) described a dual growing rod technique for early-onset scoliosis and has used this technique for treating children with CS (51). A new type of these rods can be lengthened in a non-invasive manner through a magnetic mechanism (52). Currently, the Magec system (53) and Phenix system (52) are used. The results of the Magec system are more promising than the Phenix system, i.e. plagued by the lock-up of its internal mechanism. Although multiple complications of rods were indicated in studies, it linearly increases with the number of procedures performed.

#### Expansion thoracoplasty and vertical expandable prosthetic titanium rib

Rib-based distraction techniques are to some extent similar to usual spine-based distractions; however, the proximal anchors are attached to ribs. The curve is controlled by serial distraction procedures approximately every 6 months, which grows the spine through the unfused segment (13). The concept of Thoracic Insufficiency Syndrome (TIS) was established as an inability in the thorax role in normal respiration or lung growth (54, 55). Patients with a curve >100° present a significant respiratory failure (56). According to these problems, the Vertical Expandable Prosthetic Titanium Rib (VEPTR) was developed to help lung volume, thoracic height, and lung function and correct the deformities of the thorax and spine in patients with TIS (50, 57). VEPTR's ability to improve respiratory function remains questioned (42).

#### **Convex Growth Arrest (CGA)**

CGA or the epiphysiodesis of the convexity procedure, a well-accepted technique for surgical treatment of CS, is a simpler procedure with successful results (58). This procedure is ideal for arresting curve growth in young patients with an isolated hemivertebrae and no exces-

	Table 1.	Different	treatment	options for	r congenital	scoliosis
--	----------	-----------	-----------	-------------	--------------	-----------

sive kyphosis (59-61) with a progressive curve of <70° involving  $\leq$ 5 and presenting with pure scoliosis not involving the cervical spine (62). CGA is allowing the child either to reach skeletal maturity without needing further treatment or to achieve an adequate torso height to complete the treatment with a classical vertebral arthrodesis (63).

#### Hemivertebra excision

The first Hemivertebra (HV) excision was described by Royle in 1928 (64). Children younger than 5 years of age with a fully segmented HV at the junctional regions of the spine with spinal imbalance or curve progression are ideal cases for this surgical method (16). Usually, this technique is reserved for a patient with a fixed lateral translation of the thorax which cannot be corrected by other means and pelvic obliquity (43). Anteroposterior (AP) HV resection presents reliable and long-term safety outcomes for CS concerning clinical and radiographic findings. Posterolateral (PL) excision has been performed with rather high implant failure and revision rates. PL technique is technically a more demanding and slightly faster method for HV resection. PL technique has nearly as remarkable a correction rate as the AP technique, but more minor complications. Hemivertebrectomy seems to provide a controllable untethering effect in patients with symptomatic tethered cord (65). The excision of the hemivertebra at the level lumbosacral area can improve the trunk imbalance (43). The safest level for hemivertebra resection is below the conus medullaris in lumbosacral, L3, and L4 levels. In the thoracic spine, due to the narrow canal and the least blood supply in the spine, the risk is high, therefore neuromonitoring

Congenital Scoliosis Treatment Options				
	In situ fusion			
	Growing rod			
	Expansion thoracoplasty and vertical expandable prosthetic titanium rib			
Surgical Approaches	Convex Growth Arrest (CGA)			
	Hemivertebra excision			
	Reconstructive osteotomy			
	Vertebral Column Resection (VCR)			
	Casting			
Nonsurgical Approaches	Bracing			
Journal of Pediatrics R				

is mandatory. While HV resection for CS had a higher complication rate than either hemiepiphysiodesis in situ fusion or instrumented fusion without resection, posterior HV resection in younger patients resulted in better percent correction than the other two techniques (66). The other site for hemivertebra resection is cervicodorsal hemivertebra resection.

#### **Reconstructive osteotomy**

Common operation systems for CS associated with tethered cord have the complications of untethering; however, the spinal osteotomy technique holds the potential to simultaneously correct scoliosis and decrease spinal cord tension without an extra untethering procedure (67). This technique at the thoracic apical vertebrae level, not only corrects the spine deformity but also simultaneously releases the tension of the tethered cord, resulting in improved neurologic function (68). Osteotomy planning is facilitated by preoperative 3D CT scans and rapid prototyping (69). This osteotomy planning technique is challenging cases and should be conducted by experienced surgeons.

#### Vertebral Column Resection (VCR)

VCR was performed in two ways staged anterior-posterior procedure and posterior resection (16). Total VCR combined with anterior mesh cage support can effectively correct curves in severe CS and can avoid the injury of the spine cord by spinal crispation. However, intraoperative position and neurologic complications should be considered (70). VCR has a high capability of congenital curves correcting on coronal and sagittal plane relied on the removal of deformity origin. Additionally, selecting appropriate strategies is important to deformity resection and segmental fixation according to different ages and deformity situations of the patient (71).

Results CS involves a broad range of spine deformities with or without a clearly defined etiology for the spine deformity. Advanced classification can help to categories CS for easier scientific communication, prognosticate the disease, and guide the treatment strategy. Early recognition and diagnosis before severe deformity develop is critical for effective treatment. However, there are major advances in the diagnosis of CS. Although the treatment of CS is primarily conservative with bracing and casting, effective operation systems are available. However, successful bracing and casting treatment prevent the radiographic progression of CS and avoids the need for spine surgery. The conventional surgical technique for the patient with a moderate degree of deformity can be successfully managed by fusion with instrumentation. Growing rods may be used in younger children involving long, normally segmented areas of the spine. VEPTR may be the best surgical technique for patients with significant growth remaining and associated chest wall anomalies. Besides, advanced deformities may require traction with reconstructive osteotomy or vertebral column resection. Sometimes, a reconstructive osteotomy is required to obtain a balanced spine.

#### 3. Conclusion

A multidisciplinary treatment strategy is helpful to assure the optimization of medical conditions before and after surgery. Surgeon's preference is an essential factor to choose the best treatment method.

#### **Ethical Considerations**

#### **Compliance with ethical guidelines**

Patients with congenital scoliosis may encounter different anomalies. There exist various surgical techniques with different indications.

#### Funding

This research did not receive any grant from funding agencies in the public, commercial, or non-profit sectors.

#### **Authors' contributions**

All authors equally contributed to preparing this article.

#### **Conflicts of interest**

The authors declared no conflict of interest.

#### References

- Konieczny MR, Senyurt H, Krauspe R. Epidemiology of adolescent idiopathic scoliosis. Journal of Children's Orthopaedics. 2013; 7(1):3-9. [DOI:10.1007/s11832-012-0457-4] [PMID] [PMCID]
- Rolton D, Nnadi C, Fairbank J. Scoliosis: A review. Paediatrics and Child Health. 2014; 24(5):197-203. [DOI:10.1016/j. paed.2013.09.014]
- Aebi M. The adult scoliosis. European Spine Journal. 2005; 14(10):925-48. [DOI:10.1007/s00586-005-1053-9] [PMID]

- Schwab F, el-Fegoun AB, Gamez L, Goodman H, Farcy JP. A lumbar classification of scoliosis in the adult patient: Preliminary approach. Spine. 2005; 30(14):1670-3. [DOI:10.1097/01.brs.0000170293.81234.f0] [PMID]
- Van Goethem J, Van Campenhout A, van den Hauwe L, Parizel PM. Scoliosis. Neuroimaging Clinics of North America. 2007; 17(1):105-15. [DOI:10.1016/j.nic.2006.12.001] [PMID]
- Carter OD, Haynes SG. Prevalence rates for scoliosis in US adults: Results from the first National Health and Nutrition Examination Survey. International Journal of Epidemiology. 1987; 16(4):537-44. [DOI:10.1093/ije/16.4.537] [PMID]
- 7. Schwab F, Dubey A, Gamez L, El Fegoun AB, Hwang K, Pagala M, et al. Adult scoliosis: Prevalence, SF-36, and nutritional parameters in an elderly volunteer population. Spine. 2005; 30(9):1082-5. [DOI:10.1097/01.brs.0000160842.43482. cd] [PMID]
- Hong JY, Suh SW, Modi HN, Hur CY, Song HR, Park JH. The prevalence and radiological findings in 1347 elderly patients with scoliosis. The Journal of Bone and Joint Surgery. 2010; 92(7):980-3. [DOI:10.1302/0301-620X.92B7.23331] [PMID]
- Cho KJ, Kim YT, Shin SH, Suk SI. Surgical treatment of adult degenerative scoliosis. Asian Spine Journal. 2014; 8(3):371-81.
   [DOI:10.4184/asj.2014.8.3.371] [PMID] [PMID]
- Janicki JA, Alman B. Scoliosis: Review of diagnosis and treatment. Paediatrics & Child Health. 2007; 12(9):771-6. [DOI:10.1093/pch/12.9.771] [PMID] [PMID]
- Raudenbush B, Simela A, Joseph H. A review of the evaluation, diagnosis, and nonsurgical treatment of adolescent idiopathic scoliosis. Osteopathic Family Physician. 2013; 5(4):158-68. [DOI:10.1016/j.osfp.2013.01.009]
- Hedequist D, Emans J. Congenital scoliosis. The Journal of the American Academy of Orthopaedic Surgeons. 2004; 12(4):266-75. [DOI:10.5435/00124635-200407000-00007] [PMID]
- El-Hawary R, Chukwunyerenwa C. Update on evaluation and treatment of scoliosis. Pediatric Clinics of North America. 2014; 61(6):1223-41. [DOI:10.1016/j.pcl.2014.08.007] [PMID]
- Herring JA. Tachdjian's pediatric orthopaedics: From the Texas Scottish Rite Hospital for Children. 5<sup>th</sup> ed. Amsterdam: Elsevier Health Sciences; 2013. https://books.google. com/books?id=fBkyAgAAQBAJ&printsec=frontcover#v=on epage&q&f=false
- Shands AR, Jr., Eisberg HB. The incidence of scoliosis in the state of Delaware: A study of 50,000 minifilms of the chest made during a survey for tuberculosis. The Journal of Bone and Joint Surgery. American Volume. 1955; 37-a(6):1243-9. [DOI:10.2106/00004623-195537060-00012]
- 16. Debnath UK, Goel V, Harshavardhana N, Webb JK. Congenital scoliosis - Quo vadis? Indian Journal of Orthopae-

dics. 2010; 44(2):137-47. [DOI:10.4103/0019-5413.61997] [PMID] [PMCID]

- Pourquie O. Vertebrate segmentation: From cyclic gene networks to scoliosis. Cell. 2011; 145(5):650-63. [DOI:10.1016/j.cell.2011.05.011] [PMID] [PMCID]
- Blake NS, Lynch AS, Dowling FE. Spinal cord abnormalities in congenital scoliosis. Annales de Radiologie (Paris). 1986; 29(3-4):377-9. [PMID]
- Giampietro PF, Blank RD, Raggio CL, Merchant S, Jacobsen FS, Faciszewski T, et al. Congenital and idiopathic scoliosis: Clinical and genetic aspects. Clinical Medicine & Research. 2003; 1(2):125-36. [DOI:10.3121/cmr.1.2.125] [PMID] [PMCID]
- 20. Giampietro PF, Raggio CL, Reynolds CE, Shukla SK, McPherson E, Ghebranious N, et al. An analysis of PAX1 in the development of vertebral malformations. Clinical Genetics. 2005; 68(5):448-53. [DOI:10.1111/j.1399-0004.2005.00520.x] [PMID]
- Maroto M, Bone RA, Dale JK. Somitogenesis. Development. 2012; 139(14):2453-6. [DOI:10.1242/dev.069310] [PMID] [PMCID]
- Sparrow DB, Chapman G, Wouters MA, Whittock NV, Ellard S, Fatkin D, et al. Mutation of the LUNATIC FRINGE gene in humans causes spondylocostal dysostosis with a severe vertebral phenotype. American Journal of Human Genetics. 2006; 78(1):28-37. [DOI:10.1086/498879] [PMID] [PMCID]
- Whittock NV, Sparrow DB, Wouters MA, Sillence D, Ellard S, Dunwoodie SL, et al. Mutated MESP2 causes spondylocostal dysostosis in humans. American Journal of Human Genetics. 2004; 74(6):1249-54. [DOI:10.1086/421053] [PMID] [PMCID]
- 24. Sparrow DB, Sillence D, Wouters MA, Turnpenny PD, Dunwoodie SL. Two novel missense mutations in HAIRY-AND-ENHANCER-OF-SPLIT-7 in a family with spondylocostal dysostosis. European Journal of Human Genetics. 2010; 18(6):674-9. [DOI:10.1038/ejhg.2009.241] [PMID] [PMCID]
- Turnpenny PD, Alman B, Cornier AS, Giampietro PF, Offiah A, Tassy O, et al. Abnormal vertebral segmentation and the notch signaling pathway in man. Developmental Dynamics. 2007; 236(6):1456-74. [DOI:10.1002/dvdy.21182] [PMID]
- Bulman MP, Kusumi K, Frayling TM, McKeown C, Garrett C, Lander ES, et al. Mutations in the human delta homologue, DLL3, cause axial skeletal defects in spondy-locostal dysostosis. Nature Genetics. 2000; 24(4):438-41. [DOI:10.1038/74307] [PMID]
- 27. Liu J, Wu N, Yang N, Takeda K, Chen W, Li W, et al. TBX6-Associated Congenital Scoliosis (TACS) as a clinically distinguishable subtype of congenital scoliosis: Further evidence supporting the compound inheritance and TBX6 gene dosage model. Genetics in Medicine. 2019; 21(7):1548-58. [DOI:10.1038/s41436-018-0377-x] [PMID] [PMCID]
- Mackel CE, Jada A, Samdani AF, Stephen JH, Bennett JT, Baaj AA, et al. A comprehensive review of the diagnosis and man-

agement of congenital scoliosis. Child's Nervous System. 2018; 34(11):2155-71. [DOI:10.1007/s00381-018-3915-6] [PMID]

- Cho W, Shepard N, Arlet V. The etiology of congenital scoliosis: Genetic vs environmental-a report of three monozygotic twin cases. European Spine Journal. 2018; 27(suppl 3):533-7. [DOI:10.1007/s00586-018-5604-2] [PMID]
- Bess S, Schwab F, Lafage V, Shaffrey CI, Ames CP. Classifications for adult spinal deformity and use of the scoliosis research society: Schwab adult spinal deformity classification. Neurosurgery Clinics of North America. 2013; 24(2):185-93. [DOI:10.1016/j.nec.2012.12.008] [PMID]
- Schwab F, Farcy JP, Bridwell K, Berven S, Glassman S, Harrast J, et al. A clinical impact classification of scoliosis in the adult. Spine. 2006; 31(18):2109-14. [DOI:10.1097/01. brs.0000231725.38943.ab] [PMID]
- 32. Kawakami N, Tsuji T, Imagama S, Lenke LG, Puno RM, Kuklo TR. Classification of congenital scoliosis and kyphosis: A new approach to the three-dimensional classification for progressive vertebral anomalies requiring operative treatment. Spine. 2009; 34(17):1756-65. [DOI:10.1097/ BRS.0b013e3181ac0045] [PMID]
- Dughilă C, Țiripa I. Burnei-Gavriliu classification of congenital scoliosis. Journal of Medicine and Life. 2015; 8(2):239-44.
   [PMID] [PMCID]
- Burnei G, Gavriliu S. Congenital scoliosis: An up-to-date. Journal of Medicine and Life. 2015; 8(3):388-97. [PMID] [PMCID]
- Batra S, Ahuja S. Congenital scoliosis: Management and future directions. Acta Orthopaedica Belgica. 2008; 74(2):147-60. [PMID]
- 36. Levy AR, Goldberg MS, Mayo NE, Hanley JA, Poitras B. Reducing the lifetime risk of cancer from spinal radiographs among people with adolescent idiopathic scoliosis. Spine. 1996; 21(13):1540-7. [DOI:10.1097/00007632-199607010-00011] [PMID]
- Humbert L, Steffen J, Vialle R, Dubousset J, Vital JM, Skalli W. 3D analysis of congenital scoliosis due to hemivertebra using biplanar radiography. European Spine Journal. 2013; 22(2):379-86. [DOI:10.1007/s00586-012-2539-x] [PMCID]
- Belmont PJJr, Kuklo TR, Taylor KF, Freedman BA, Prahinski JR, Kruse RW. Intraspinal anomalies associated with isolated congenital hemivertebra: The role of routine magnetic resonance imaging. The Journal of Bone and Joint Surgery. 2004; 86-a(8):1704-10. [DOI:10.2106/00004623-200408000-00014]
- Yazici M, Acaroglu ER, Alanay A, Deviren V, Cila A, Surat A. Measurement of vertebral rotation in standing versus supine position in adolescent idiopathic scoliosis. Journal of Pediatric Orthopedics. 2001; 21(2):252-6. [DOI:10.1097/00004694-200103000-00025] [PMID]
- McMaster MJ. Spinal growth and congenital deformity of the spine. Spine. 2006; 31(20):2284-7. [DOI:10.1097/01. brs.0000238975.90422.c4] [PMID]

- 41. Tikoo A, Kothari MK, Shah K, Nene A. Current concepts

  Congenital scoliosis. The Open Orthopaedics Journal.
  2017; 11:337-45. [DOI:10.2174/1874325001711010337]
  [PMID] [PMCID]
- Cunin V. Early-onset scoliosis: Current treatment. Orthopaedics & Traumatology, Surgery & Research. 2015; 101(suppl 1):S109-18. [DOI:10.1016/j.otsr.2014.06.032] [PMID]
- Canale ST, Beaty JH. Campbell's operative orthopaedics. 12<sup>th</sup> ed. Philadelphia: Elsevier Mosby; 2017. https://books. google.com/books?id=1Bvfn-1ZRWgC&printsec=frontcov
- Demirkiran HG, Bekmez S, Celilov R, Ayvaz M, Dede O, Yazici M. Serial derotational casting in congenital scoliosis as a time-buying strategy. Journal of Pediatric Orthopaedics. 2015; 35(1):43-9. [DOI:10.1097/BPO.00000000000229] [PMID]
- Fletcher ND, McClung A, Rathjen KE, Denning JR, Browne R, Johnston III CE. Serial casting as a delay tactic in the treatment of moderate-to-severe early-onset scoliosis. Journal of Pediatric Orthopaedics. 2012; 32(7):664-71. [DOI:10.1097/BPO.0b013e31824bdb55] [PMID]
- Morillon S, Thumerelle C, Cuisset JM, Santos C, Matran R, Deschildre A. [Effect of thoracic bracing on lung function in children with neuromuscular disease (French)]. Annales de Réadaptation et de Médecine Physique. 2007; 50(8):645-50. [DOI:10.1016/j.annrmp.2007.03.018] [PMID]
- Winter RB, Moe JH. The results of spinal arthrodesis for congenital spinal deformity in patients younger than five years old. The Journal of Bone and Joint Surgery. 1982; 64(3):419-32. [DOI:10.2106/00004623-198264030-00013]
- McMaster MJ, David CV. Hemivertebra as a cause of scoliosis. A study of 104 patients. The Journal of Bone and Joint Surgery. 1986; 68(4):588-95. [DOI:10.1302/0301-620X.68B4.3733836] [PMID]
- McMaster MJ, Singh H. Natural history of congenital kyphosis and kyphoscoliosis. A study of one hundred and twelve patients. The Journal of Bone & Joint Surgery. 1999; 81(10):1367-83. [DOI:10.2106/00004623-199910000-00002] [PMID]
- Matsumoto M, Watanabe K, Hosogane N, Toyama Y. Updates on surgical treatments for pediatric scoliosis. Journal of Orthopaedic Science. 2014; 19(1):6-14. [DOI:10.1007/ s00776-013-0474-2] [PMID] [PMCID]
- Akbarnia BA, Marks DS, Boachie-Adjei O, Thompson AG, Asher MA. Dual growing rod technique for the treatment of progressive early-onset scoliosis: A multicenter study. Spine. 2005; 30(suppl 17):S46-57. [DOI:10.1097/01. brs.0000175190.08134.73] [PMID]
- Miladi L, Dubousset JF. Magnetic powered extensible rod for thorax or spine. In: Akbarnia BA, Yazici M, Thompson GH, editors. The Growing Spine: Management of Spinal Disorders in Young Children. Berlin, Heidelberg: Springer Berlin Heidelberg; 2010. [DOI:10.1007/978-3-540-85207-0\_47]

- Cheung KMC, Cheung JPY, Samartzis D, Mak KC, Wong YW, Cheung WY, et al. Magnetically controlled growing rods for severe spinal curvature in young children: A prospective case series. The Lancet. 2012; 379(9830):1967-74. [DOI:10.1016/S0140-6736(12)60112-3]
- 54. Campbell RM Jr, Smith MD, Mayes TC, Mangos JA, Willey-Courand DB, Kose N, et al. The characteristics of thoracic insufficiency syndrome associated with fused ribs and congenital scoliosis. The Journal of Bone and Joint Surgery. 2003; 85-a(3):399-408. [DOI:10.2106/00004623-200303000-00001] [PMID]
- 55. Campbell RM Jr. VEPTR: Past experience and the future of VEPTR principles. European Spine Journal. 2013; 22(suppl 2):S106-17. [DOI:10.1007/s00586-013-2671-2] [PMID] [PMCID]
- Lin Y, Shen J, Chen L, Yuan W, Cong H, Luo J, et al. Cardiopulmonary function in patients with congenital scoliosis: An observational study. The Journal of Bone and Joint Surgery. 2019; 101(12):1109-18. [DOI:10.2106/JBJS.18.00935] [PMID]
- 57. Campbell RM Jr, Adcox BM, Smith MD, Simmons JW, 3rd, Cofer BR, Inscore SC, et al. The effect of mid-thoracic VEPTR opening wedge thoracostomy on cervical tilt associated with congenital thoracic scoliosis in patients with thoracic insufficiency syndrome. Spine. 2007; 32(20):2171-7. [DOI:10.1097/BRS.0b013e31814b2d6c] [PMID]
- Alanay A, Dede O, Yazici M. Convex instrumented hemiepiphysiodesis with concave distraction: A preliminary report. Clinical Orthopaedics and Related Research. 2012; 470(4):1144-50. [DOI:10.1007/s11999-011-1878-y] [PMID] [PMCID]
- Keller PM, Lindseth RE, DeRosa GP. Progressive congenital scoliosis treatment using a transpedicular anterior and posterior convex hemiepiphysiodesis and hemiarthrodesis: A preliminary report. Spine. 1994; 19(17):1933-9. [DOI:10.1097/00007632-199409000-00013] [PMID]
- Thompson AG, Marks DS, Sayampanathan SR, Piggott H. Long-term results of combined anterior and posterior convex epiphysiodesis for congenital scoliosis due to hemivertebrae. Spine. 1995; 20(12):1380-5. [DOI:10.1097/00007632-199506020-00009] [PMID]
- Marks DS, Sayampanathan SR, Thompson AG, Piggott H. Long-term results of convex epiphysiodesis for congenital scoliosis. European Spine Journal. 1995; 4(5):296-301. [DOI:10.1007/BF00301039] [PMID]
- Winter RB, Lonstein JE, Denis F, Sta-Ana de la Rosa H. Convex growth arrest for progressive congenital scoliosis due to hemivertebrae. Journal of Pediatric Orthopedics. 1988; 8(6):633-8. [DOI:10.1097/01241398-198811000-00001] [PMID]
- Kieffer J, Dubousset J. Combined anterior and posterior convex epiphysiodesis for progressive congenital scoliosis in children aged < or = 5 years. European Spine Journal. 1994; 3(2):120-5. [DOI:10.1007/BF02221453] [PMID]

- 64. Benli IT, Aydin E, Alanay A, Uzumcugil O, Buyukgullu O, Kis M. Results of complete hemivertebra excision followed by circumferential fusion and anterior or posterior instrumentation in patients with type-IA formation defect. European Spine Journal. 2006; 15(8):1219-29. [DOI:10.1007/s00586-005-0039-y] [PMID] [PMCID]
- Jalanko T, Rintala R, Puisto V, Helenius I. Hemivertebra resection for congenital scoliosis in young children: Comparison of clinical, radiographic, and health-related quality of life outcomes between the anteroposterior and posterolateral approaches. Spine. 2011; 36(1):41-9. [DOI:10.1097/ BRS.0b013e3181ccafd4] [PMID]
- 66. Yaszay B, O'Brien M, Shufflebarger HL, Betz RR, Lonner B, Shah SA, et al. Efficacy of hemivertebra resection for congenital scoliosis: A multicenter retrospective comparison of three surgical techniques. Spine. 2011; 36(24):2052-60. [DOI:10.1097/BRS.0b013e318233f4bb] [PMID]
- Hsieh PC, Ondra SL, Grande AW, O'Shaughnessy BA, Bierbrauer K, Crone KR, et al. Posterior vertebral column subtraction osteotomy: A novel surgical approach for the treatment of multiple recurrences of tethered cord syndrome.Journal of neurosurgery. Spine. 2009; 10(4):278-86.
   [DOI:10.3171/2008.10.SPINE08123] [PMID]
- Huang JH, Yang WZ, Shen C, Chang MS, Li H, Luo ZJ, et al. Surgical treatment of congenital scoliosis associated with tethered cord by thoracic spine-shortening osteotomy without cord detethering. Spine. 2015; 40(20):E1103-9. [DOI:10.1097/BRS.00000000001035] [PMID]
- Guarino J, Tennyson S, McCain G, Bond L, Shea K, King H. Rapid prototyping technology for surgeries of the pediatric spine and pelvis: Benefits analysis. Journal of Pediatric Orthopedics. 2007; 27(8):955-60. [DOI:10.1097/ bpo.0b013e3181594ced] [PMID]
- Yang BH, Li HP, He XJ, Zhao B, Zhang C, Zhang T, et al. [Total vertebral column resection combined with anterior mesh cage support for the treatment of severe congenital kyphoscoliosis (Chinese)]. Zhongguo Gu Shang. 2014; 27(5):358-62. [PMID]
- Wang Y, Lu N, Zhang Y, Liu L, Zhao Z, Yang Z, et al. [Posterior deformity vertebra resection with pedicle instrumentation in treatment of congenital scoliosis or kyphoscoliosis in child and adolescent patients (Chinese)]. Zhongguo Xiu Fu Chong Jian Wai Ke Za Zhi. 2010; 24(4):424-9. [PMID]

This Page Intentionally Left Blank