

Case Report:

Congenital Lacrimal Sac Fistula: A Case Report and Literature Review

Amir Ahmadzadeh Amiri¹ , Asadollah Farrokhfar², Ahmad Ahmadzadeh Amiri^{2*}

1. Department of Medicine, School of Medicine, Tehran University of Medical Sciences, Tehran, Iran

2. Department of Ophthalmology, Clinical Research Development Unit of Bu-Ali Sina Hospital, Mazandaran University of Medical Sciences, Sari, Iran.

**Citation** Ahmadzadeh Amiri A, Farrokhfar A, Ahmadzadeh Amiri A. Congenital Lacrimal Sac Fistula: A Case Report and Literature. Journal of Pediatrics Review. 2020; 8(4):261-266. <http://dx.doi.org/10.32598/jpr.8.4.854.1> <http://dx.doi.org/10.32598/jpr.8.4.854.1>**Article info:**

Received: 02 Oct 2019

First Revision: 03 Nov 2019

Accepted: 07 Dec 2019

Published: 01 October 2020

Key Words:Fistula, Congenital,
Lacrimal sac, Surgery**ABSTRACT**

Introduction: Congenital lacrimal sac fistula is a rare anomaly of the lacrimal system in which, an epithelium-lined lacrimal tract is connected to the skin through a fistula. In most cases, it usually presents as an asymptomatic unilateral lesion located inferolateral to the medial canthus. Several studies reported that congenital lacrimal sac fistulas may be associated with systemic anomalies like Down syndrome, renal agenesis, etc. However, in this case, we aimed to report a patient with isolated bilateral congenital lacrimal sac fistula and its surgical management.

Case presentation: A previously healthy 17 years old female presented with the complaint of intermittent watery discharge from her left eye since a few months ago. Physical examination revealed a small orifice in the skin at about 4 mm from the medial canthus on the medial side in both eyes without any signs of inflammation. Probing and irrigation in the left eye disclosed communication with the puncta and nose. Surgical repair was carried out through fistulectomy which successfully controlled the patient's lacrimation.

Conclusions: Recent advances in surgical techniques have shown better rates of success in relieving the patient's lacrimation through fistulectomy than the simple excision methods. Our experience with the case presented here demonstrates that this lacrimal system anomaly can be treated successfully by surgical intervention.

1. Introduction

A Congenital lacrimal sac fistula is a rare anomaly of the lacrimal system in which, an epithelium-lined lacrimal tract is connected to the skin (1). Most cases are unilateral and located inferolateral to the medial canthus. In most fistulas, the lesions are asymp-

tomatic and are found accidentally during routine clinical examinations (2). This report aimed to describe an interesting case of a bilateral congenital lacrimal sac fistula that was presented with unilateral epiphora managed surgically to alleviate the patient's symptoms.

* Corresponding Author:

Ahmad Ahmadzadeh Amiri, MD.

Address: Department of Ophthalmology, Clinical Research Development Unit of Bu-Ali Sina Hospital, Mazandaran University of Medical Sciences, Sari, Iran.

Tel: +98 (911) 1519257

E-mail: ahmadzdh@yahoo.com

2. Case Presentation

A generally healthy 17-year-old girl was presented with the chief complaint of intermittent watery discharge from her left eye since a few months ago. The slit-lamp biomicroscopic examination of the anterior segment and funduscopy were unremarkable. Ocular motility was also normal. Her family history was negative for any similar problems. Two small orifices were detected in the skin at about 4 mm from the medial canthus on the medial side in both eyes (Figures 1 and 2). She did not have any complaints about her right eye at the time of referral. Probing and irrigation of the cutaneous opening of fistula in the left eye disclosed communication with the puncta and nose. The opening was cleared with no evidence of any inflammation.

An operation was performed under general anesthesia. We clarified that the fistula was connected to the lacrimal drainage system by simultaneous guided probing of the skin orifice and punctum until they were in contact with each other. The evaluation of the lower lacrimal system revealed the patency of the nasolacrimal duct. In the left eye, fistulectomy was carried out after performing a fusiform skin incision around the fistulous opening. The base of the fistula was closed with a 6-0 Vicryl suture, and the surrounding skin was enclosed using a 6-0 silk suture (Figure 3). The patency of the lacrimal drainage system was confirmed using fluorescein dye irrigation.

In histopathology examination, the excised tracts revealed duct lined by stratified squamous epithelium. At 4 months of postoperative follow-up examination, the patient declared resolution of epiphora, and no skin hole was detectable. She also did not report any complaints about her right eye.

The patient was informed of being reported in medical journals and ensured her confidentiality and written informed consent was also obtained.

3. Discussion and Review of Literature

The ectoderm cord on the surface constitutes nasolacrimal apparatus embryologically to form the canaliculi proximally, and the lacrimal sac and nasolacrimal duct distally. The embedded ectodermal cord is canalized throughout the length of the nasolacrimal apparatus. Aberrant out-budding of the embedded ectodermal cord or incomplete disconnection of the cord from the surface epithelium can lead to exceptionally extra puncta and canaliculi (3). These developmental anomalies of lacrimal fistulas are rare with an estimated occurrence of 1 in 2000 live births (4).

Although most cases of these fistulas remain asymptomatic, a complaint of watery discharge is often delayed for many years because of the evaporation of small amounts of tear leakage (5). In our case, the patient had a history of intermittent epiphora for many months before referring, so the case was discovered rather late. Up until a few years ago, a simple skin excision with electrocauterization was usually used to alleviate the patient's symptoms with little success, but recently, better results can be obtained with simple fistulectomy in most cases (6). In this case, fistulectomy alone relieved the patient's lacrimation.

Anomalies of the lacrimal apparatus can cause partial or complete obstruction of the lacrimal drainage system. These anomalies include punctal atresia, canalicular atresia, dacryostenosis, sac diverticula, and congenital fistula, present in one eye or extremely rare in both eyes (7, 8). The lesions are mostly located inferolateral to the medial canthus; however, atypi-

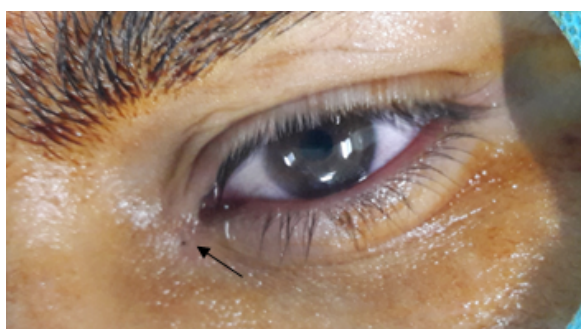

Journal of Pediatrics Review

Figure 1. A small skin hole of lacrimal fistula located approximately 4.0 mm medial to the medial canthus (arrow) of the left eye in an Iranian girl

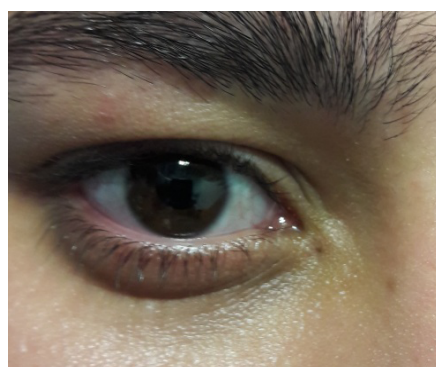

Journal of Pediatrics Review

Figure 2. A small asymptomatic skin hole of lacrimal fistula located medial to the medial canthus of the right eye

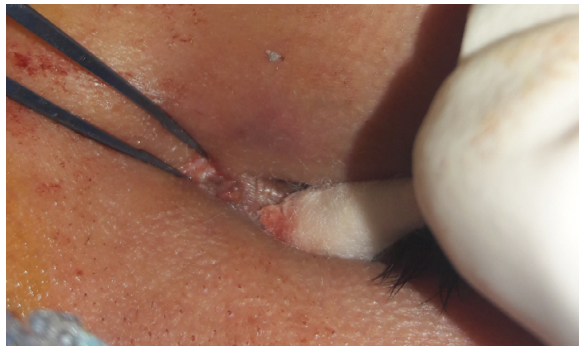

Journal of Pediatrics Review

Figure 3. Fistulectomy in the left eye

Closure of the opening using 6-0 chromic, and closure of the skin using 6-0 silk sutures

cal cases of congenital lacrimal sac fistula have also been reported, located on the temporal side of the lateral canthus (9). Lacrimal fistula can be associated with systemic anomalies. Singh et al. and Keserü et al.

separately described two cases of congenital bilateral lacrimal fistulae with nasolacrimal duct obstruction in a patient with Down syndrome managed by bilateral probing and fistulectomy (10, 11).

Bilateral lacrimal fistula has been previously reported in a patient with the VACTERL (vertebral anomalies, anal atresia, cardiac malformations, tracheoesophageal fistula, renal anomalies, and limb anomalies) (17). Some of these associations with systemic anomalies are listed in Table 1.

4. Conclusion

Our case demonstrates that this lacrimal system anomaly can be treated successfully by surgical intervention.

Table 1. A few previously reported congenital lacrimal fistula (CLF) associated with systemic anomalies

Author(s)	Publication Year	Associated Anomalies	Case(s)
Sullivan et al. (12)	1992	Down syndrome	Five cases of unilateral CLF
Al-Salem et al. (13)	2014	Down syndrome	Two patients out of 15 cases had CLF
Lee et al. (14)	2012	Down syndrome	Report of 8 cases of CLF in 198 Down syndrome patients
Keserü et al. (11)	2010	Down syndrome	A case of unilateral dacryocystitis with CLF
Singh et al. (10)	2013	Down syndrome	A 3 years old female with bilateral CLF
Satchi et al. (15)	2010	Down syndrome	One case out of 23 patients with CLF
Harrison et al. (17)	2002	VACTERL	A 19 years old man with VACTERL associated with bilateral CLF
Mukherji et al. (16)	1972	Preauricular sinuses	A case with fistula
Satchi et al. (15)	2010	Preauricular sinuses	Two cases out of 23 patients with CLF
Ghosh et al. (18)	2015	Ectrodactyly-ectodermal dysplasia-clefting syndrome	A 17 years old male with lobster claw deformity and CLF
Elmann et al. (19)	2015	Ectrodactyly-ectodermal dysplasia-clefting syndrome	A 9 years old girl with Lobster claw deformity and CLF
Tien et al. (20)	2006	Ectrodactyly-ectodermal dysplasia-clefting syndrome	A case of lobster claw deformity with bilateral CLF
Altun et al. (21)	2015	Renal agenesis and ectopic pelvic kidney	A 12 years old boy with renal agenesis and CLF
Turan-Vural et al. (22)	2012	Uterus didelphys and renal agenesis	A 30 years old female with uterus didelphys, renal agenesis, and CLF
Onaran et al. (23)	2009	CHARGE syndrome	A case of multisystem anomalies with CLF
Michaelides et al. (24)	2002	Hypospadias and hypertelorism	A case of urogenital and orbital anomalies with CLF
Akdemir et al. (25)	1991	Orbital meningocele	A case of right naso-orbital meningocele associated with bilateral CLF

Journal of Pediatrics Review

CHARGE: Coloboma, Heart defects, Atresia choanae, Growth Retardation, Genital abnormalities, and Ear abnormalities; CLF: Congenital Lacrimal Fistula; VACTERL, Vertebral anomalies, Anal atresia, Cardiac malformations, Tracheoesophageal fistula, Renal anomalies, and Limb anomalies.

Ethical Considerations

Compliance with ethical guidelines

The study was done in compliance with ethical guidelines and the Declaration of Helsinki. Informed consent was obtained from the study case.

Funding

This research did not receive any specific grant from funding agencies in public, commercial, or non-profit sectors.

Authors' contributions

All authors contributed in preparing this article.

Conflicts of interest

The authors declared no conflict of interest.

References

- Maden A, Yilmaz S, Tue M. Hereditary lacrimal fistula. *Orbit*. 2008; 27(1):69-72. [DOI:10.1080/01676830601174619] [PMID]
- Song BY, Ji YS, Wu MH, Jeong SK, Yoon KC. The clinical manifestations and treatment results of congenital lacrimal fistula. *Journal of the Korean Ophthalmological Society*. 2006; 47(6):871-6.
- Zhuang L, Sylvester CL, Simons JP. Bilateral congenital lacrimal fistulae: A case report and review of the literature. *Laryngoscope*. 2010; 120(Suppl 4):S230. [DOI:10.1002/lary.21697] [PMID]
- François J, Bacskulin J. External congenital fistulae of the lacrimal sac. *Ophthalmologica*. 1969; 159(4):249-61. [DOI:10.1159/000305922] [PMID]
- Blanksma LJ, vd Pol BA. Congenital fistulae of the lacrimal gland. *British Journal of Ophthalmology*. 1980; 64(7):515-7. [DOI:10.1136/bjo.64.7.515] [PMID] [PMCID]
- Song BY, Kang HR, Kim SD. The clinical evaluation of congenital lacrimal fistula. *Journal of Korean Ophthalmological Society*. 2004; 45(10):1603-8.
- Rudolph C, Rudolph A, Hostetter M, Lister GE, Lister G, Siegel N. *Rudolph's Pediatrics*. Berkshire: McGraw-Hill Professional; 2003. <https://books.google.com/books?id=OJ6G3E1YOEwC&dq>
- Cahill KV, Burns JA. Management of epiphora in the presence of congenital punctal and canalicular atresia. *Ophthalmic Plastic and Reconstructive Surgery*. 1991; 7(3):167-72. [DOI:10.1097/00002341-199109000-00003] [PMID]
- Kim GN, Huh HD, Park JM, Seo SW. An atypical case of lacrimal sac fistula located on the temporal side of the lateral canthus. *Korean Journal of Ophthalmology*. 2012; 26(6):462-4. [DOI:10.3341/kjo.2012.26.6.462] [PMID] [PMCID]
- Singh M, Singh U. Bilateral congenital lacrimal fistula in down syndrome. *Middle East African Journal of Ophthalmology*. 2013; 20(3):263-4. [DOI:10.4103/0974-9233.114807] [PMID] [PMCID]
- Keserü M, Richard G, Galambos P. A case of bilateral lacrimal fistula associated with Down syndrome. *Orbit*. 2010; 29(3):152-3. [DOI:10.3109/01676830903556468] [PMID]
- Sullivan TJ, Clarke MP, Brazel S, Morin JD, Pashby RC. Congenital lacrimal fistula associated with Down's syndrome. *American Journal of Ophthalmology*. 1992; 113(2):215-6. [DOI:10.1016/S0002-9394(14)71544-2]
- Al-Salem K, Gibson A, Dolman PJ. Management of congenital lacrimal (anlage) fistula. *British Journal of Ophthalmology*. 2014; 98(10):1435-6. [DOI:10.1136/bjophthalmol-2013-304854] [PMID]
- Lee S, Kim N, Khwarg SI, Choung HK, Lee MJ. Congenital lacrimal fistula associated with Down syndrome. *Graefes Archive for Clinical and Experimental Ophthalmology*. 2012; 250(10):1515-9. [DOI:10.1007/s00417-012-2081-x] [PMID]
- Satchi K, McNab AA. Double lacrimal puncta: Clinical presentation and potential mechanisms of epiphora. *Ophthalmology*. 2010; 117(1):180-3.e2. [DOI:10.1016/j.optha.2009.06.054] [PMID]
- Mukherji R, Mukhopadhyay SD. Congenital bilateral lacrimal and pre-auricular fistulas. *American Journal of Ophthalmology*. 1972; 73(4):595-6. [DOI:10.1016/0002-9394(72)90015-3]
- Harrison AR, Daily RA, Wobig JL. Bilateral congenital lacrimal anlage ducts (lacrimal fistula) in a patient with the VACTERL association. *Ophthalmic Plastic & Reconstructive Surgery*. 2002; 18(2):149-50. [DOI:10.1097/00002341-200203000-00011] [PMID]
- Ghosh D, Saha S, Basu SK. Bilateral congenital lacrimal fistulas in an adult as part of ectrodactyly-ectodermal dysplasia-clefting syndrome: A rare anomaly. *Indian Journal of Ophthalmology*. 2015; 63(10):800-3. [DOI:10.4103/0301-4738.171524] [PMID] [PMCID]
- Elmann S, Hanson SA, Bunce CN, Shinder R. Ectrodactyly ectodermal dysplasia clefting (EEC) syndrome: a rare cause of congenital lacrimal anomalies. *Ophthalmic Plastic & Reconstructive Surgery*. 2015; 31(2):e35-7. [DOI:10.1097/IOP.0000000000000060] [PMID]

20. Tien AM, Tien DR. Bilateral congenital lacrimal sac fistulae in a patient with ectrodactyly-ectodermal dysplasia-clefting syndrome. *Journal of AAPOS*. 2006; 10(6):577-8. [DOI:10.1016/j.jaapos.2006.02.013] [PMID]
21. Altun A, Kurna SA, Sengor T, Altun G, Oflaz A, Sonmez HS. Unilateral congenital lacrimal fistula with renal agenesis and pelvic kidney: A case report and review of the literature. *Case Reports in Ophthalmological Medicine*. 2015; 2015:368950. [DOI:10.1155/2015/368950] [PMID] [PMCID]
22. Turan-Vural E, Atmaca F, Unlu C, Erdogan G, Bayramlar H. Unilateral lacrimal fistula in a patient with uterus didelphys and renal agenesis. *International Ophthalmology*. 2012; 32(1):67-9. [DOI:10.1007/s10792-011-9510-4] [PMID]
23. Onaran Z, Yimazbaş P, Ornek K. Bilateral punctum atresia and lacrimal sac fistula in a child with CHARGE syndrome. *Clinical & Experimental Ophthalmology*. 2009; 37(9):894-5. [DOI:10.1111/j.1442-9071.2009.02187.x] [PMID]
24. Michaelides M, Aclimandos W. A novel case of hypertelorism, hypospadias, strabismus, and bilateral congenital lacrimal fistulae. *Journal of Pediatric Ophthalmology and Strabismus*. 2002; 39(5):307-9. [DOI:10.3928/0191-3913-20020901-14] [PMID]
25. Akdemir H, Paşaoğlu A, Ekinciler OF, Selçuklu A, Karaküçük S, Oktem IS. Unilateral naso-orbital meningocele and bilateral congenital fistulae of the lacrimal passages. *Acta Ophthalmologica (Copenh)*. 1991; 69(5):680-3. [DOI:10.1111/j.1755-3768.1991.tb04861.x] [PMID]

This Page Intentionally Left Blank
