**Accepted Manuscript** 

**Accepted Manuscript (Uncorrected Proof)** 

Title: Case Report of Langerhans Cell Histiocytosis (LCH) in the Scapula Presented to Bouali Sina

Hospital, Sari, Iran at January 2020

Authors: Mehran Razavipour<sup>1</sup>, Salman Ghaffari<sup>1</sup>, Soroosh Fateh<sup>2</sup>, Mahdi Ahmadi<sup>2</sup>\*

1. Assistant Professor of Orthopedic Surgery, Orthopedic Research Center, Mazandaran University of

Medical Science, Sari, Iran.

2. Resident of Orthopedic Surgery, Orthopedic Research Center, Mazandaran University of Medical

Science, Sari, Iran.

\*Corresponding author: Mehdi Amadi, Resident of Orthopedic Surgery, Orthopedic Research

Center, Mazandaran University of Medical Science, Sari, Iran. Email: med.ahmadi@gmail.com

To appear in: Journal of Pediatrics Review

**Received date: 2021/10/06** 

**Revised date:** 2022/01/11

Accepted date: 2022/02/13

1

This is a "Just Accepted" manuscript, which has been examined by the peer-review process and has been accepted for publication. A "Just Accepted" manuscript is published online shortly after its acceptance, which is prior to technical editing and formatting and author proofing. Journal of Pediatrics Review provides "Just Accepted" as an optional and free service which allows authors to make their results available to the research community as soon as possible after acceptance. After a manuscript has been technically edited and formatted, it will be removed from the "Just Accepted" web site and published as a published article. Please note that technical editing may introduce minor changes to the manuscript text and/or graphics which may affect the content, and all legal disclaimers that apply to the journal pertain.

### Please cite this article as:

Razavipour M, Ghaffari S, Fateh S, Ahmadi M. Case Report of Langerhans Cell Histiocytosis (LCH) in the Scapula Presented to Bouali Sina Hospital, Sari, Iran at January 2020. Journal of Pediatrics Review. Forthcoming 2022.

### Abstract

Langerhans cell histiocytosis (LCH) is an uncommon hematological disorder-affecting infant and young child.LCH is a rare disorder of the reticuloendothelial system associated with proliferation of Langerhans cells and mature eosinophils. LCH can involve any bone, but the most common are pelvis, ribs, skull, long bones, vertebra, and facial bones. In this article, we report a case of LCH in a 15-months-old child involving the scapula and round shape swelling on left scapula with no erythema or tenderness and normal passive range of motion of shoulder and also aggressive periosteal reaction led to the diagnosis of LCH. This patient undergone surgery and received chemotherapy with no complications or any recurrence after two years follow up The purpose of reporting this case is to discuss clinical and radiological and histopathology features of LCH and role of doctors in diagnosing and managing such lesions.

**Keywords**: Langerhans cell histiocytosis, LCH, Scapula

## **Introduction:**

Langerhans cells are macrophages body organs whom proliferation is in an abnormal way, and they thought to be responsible for a disease called Langerhans Cells Histiocytosis (LCH) which can damage bone, skin, lymph nodes, lung, liver, spleen and bone marrow. (1,2)

LCH happens in any age group but it has a peak in 5-15 years. (3,4)

In flat bones like skull there is a variant of LCH called Eosinophilic granuloma (EG) which usually presents with skeletal features. (5)

Diagnosis of LCH is based on biopsy and histological study. Although children usually present with pain and it is the most common symptom, but it has no specific clinical features and radiological appearance. (6)

Outcome of LCH varies from spontaneous resolution to progressive multisystem disorder. (7) In this case we are presenting a 15 months old boy with LCH of scapula

## **Case Repot:**

A 15-month old baby boy was presented to pediatrics clinic with a mass on the posterior aspect of his left shoulder which his mother had found 1 month earlier. He had a history of trauma to the shoulder from falling down the chair 2 months preferably.

They didn't detect any symptoms of fever, chill, night sweats or weight loss and his mother didn't attack any abnormality in using the left arm.

He had no other past medical history and his family were healthy without any history of malignancy.

On physical examination there was a round shape swelling on left scapula with no erythema or tenderness, passive range of motion in both shoulders were similar.

Results of paraclinical examinations are shown in table 1.

Table 1- results of paraclinical studies

Hemoglobin	11.3	CRP	23
WBC	4570	ESR	7
Neutrophil	32.6%	Creatinine	0.42
Lymphocyte	55%	Calcium	9.2
Platelet	378000	Phosphor	4.6
AST	33	Magnesium	1.75
ALT	8	Serum Albumin	3.76
Alkaline phosphatase	777	Total protein	6.3
LDH	328	Bilirubin	0.1 (0.04)
		Total(Direct)	

On radiography, there was a round lucent structure in left scapula (figure-1).

Computed Tomography (CT scan) showed a soft tissue mass in body of left scapula with expansion to anterior cortex and disruption of posterior cortex, this lesion expanded to bulk of Infraspinatus and teres minor muscles (Figure-2).

Magnetic Resonance Imaging (MRI) with and without Gadolinium injection was performed that revealed a heterogenous enhancing expansile mass (33\*26\*22 mm) in the left scapula with marked peripheral muscles enhancement and edema and a few lymph nodes in the left axillary region without intrathoracic invasion or involvement of humorous(Figure-3).

Histopathology reveal a mesenchymal neoplasm composed of diffuse infiltration of histiocytes with lobulated, indented nuclei and eosinophilic cytoplasm admixed by many eosinophilic (Figure-4).

Abdominopelvic sonography was normal.

Bone marrow aspiration showed normal cellular marrow and in biopsy of bone marrow, there were Langerhans cells infiltration.

He undergone surgery to remove the tumor and a little of healthy tissue around it.

The patient received 6 weeks of vinblastine 0.2 mg/kg body weight along with oral prednisolone 1 mg/kg body weight.

A repeat examination and imaging were done 3 months after completion of chemotherapy did not reveal any activity noted previously.

The patient is currently being followed up for last 1 years without any recurrence.

### **Discussion**

LCH is a disease that happens in children more than other age groups, male gender is more affected, and it occurs most in age 1-3 years. (8-9) The annual incidence of LCH has been estimated to be 2 to 10 cases per 1 million children aged 15 years or younger (10)

Head and neck are the most common area that this disease presented in. (11)

We can use imaging and they play a key role to achieve diagnosis and in management of LCH, especially in isolated bone lesions. Computed tomography (CT) also can be used as the initial modality of diagnosis. Although LCH has no pathognomonic radiologic appearance, it has characteristics such as well-defined lytic lesion with a punched-out appearance .(12)

Before confirming of LCH as a diagnosis for a isolated bone lesion, a complete evaluation of skeletal system should be done, searching to find other bone lesions. (13-14)

We should try to confirm diagnosis of LCH by biopsy if possible, to rule out other bony lesions with a similar radiologic appearance. This disease can be self-limited and regress spontaneously, or it can be progressive, so the course is unpredictable. Therefore, for choosing treatment options routine imaging must be done and patient must be followed up long time after resolution.(12)

Because of its low prevalence and variable location of bone lesions, and because of variability in severity and different types of LCH, there is no a definite guideline for treatment of this disease.

Chemotherapy and other aggressive treatment options can be used in multisystem form of LCH. Bezdjian et al. reviewed 201 patients from 45 published studies of isolated LCH bony lesions and formulated a systematic algorithm for diagnosis, investigations and management (15)

Age of diagnosis of isolated LCH varies from 2 weeks to 17 years with a mean age of 8.1±4.3 years. The usual symptoms were swelling (64%), pain and swelling (18%), and pain only (9%) while some patients even presented with torticollis, paresthesia, and bleeding. LCH bony lesions were located in the skull (61%), orbit (24%), cervical spine (8%), and mandible (4%) and each of these sites may be a part of either unifocal unisystem, multifocal unisystem, or multisystem disease, but isolated solitary lesions of the orbit was not common (15).

Our patient was a 15-month old baby and the disease was presented only with swelling at the posterior aspect of his left shoulder area without evidence of any other foci of eosinophilic granulomas anywhere else in the body.

In the literature there are different kinds of management of solitary bone lesion and many authors suggest treatment with different modalities, such as observation, surgical curettage, radiation therapy, steroid injections, and chemotherapy, or a combination of two or more, with good prognosis (16-17).

Because of the similarity of this disease to neoplasia, the hypothesis highlighting led to establish trials using chemotherapy and radiation therapy as one of the ways to eradicate the lesion.

Radiation and chemotherapy have been used for unifocal lesions that fail spontaneous resolution and are difficult to resect surgically (18-19).

Furthermore, the rate of recurrence of isolated bone lesion is very low despite modality of treatment (20).

Intra lesion injection of steroids leads to a high rate of recurrence, so this treatment option has been avoided (10-15).

Radiation, even though administered to the localized area of involvement, has its accompanying complications, such as: skin necrosis, hair loss, neurological damage (21)

By considering benefits and side effects of each treatment, we choose surgery followed by chemotherapy for our patient. Now he is a healthy boy without any sequelae of disease and he has no evidence of recurrence.

### Conclusion

Diagnosed as an isolated solitary bone lesion of LCH in scapula, our patient after mass removal received vinblastine chemotherapy without evidence of any complications and without any recurrence over the 2 years of follow up.

In our opinion, chemotherapy is a relatively safe and

effective treatment option after surgery in pediatric patients and may be considered adjuvant modality of choice in isolated solitary as well multisystem LCH.

# Acknowledgments

The authors express their gratitude and appreciation to the parents of the mentioned child for their support and permission to publish this report and also acknowledge the librarians at The Bouali Sina Hospital Medical Library for their assistance in performing the literature search.

Figure-1 Accepted Manuscript

Figure-2

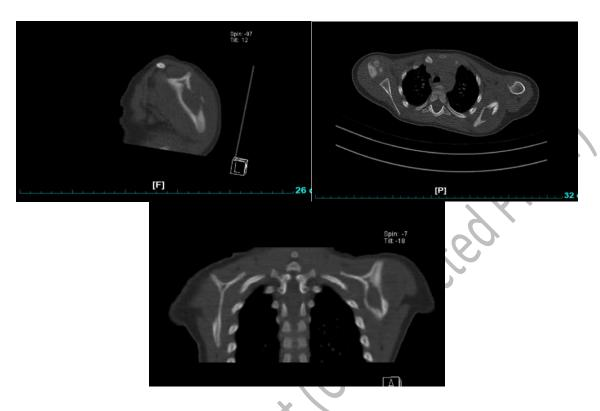

Figure-3

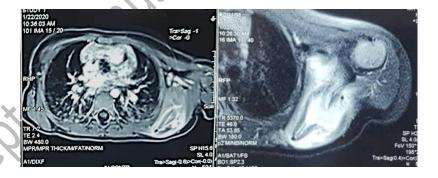



#### References:

- 1. Parikh SN, Desai VR, Gupta A, Anton CG. Langerhans cell histiocytosis of the clavicle in a 13-year-old boy. Case Rep Orthop 2014; 2014:510287.
- 2. Henry RJ, Sweeney EA. Langerhans' cell histiocytosis: case reports and literature review. Pediatr Dent1996; 18(1):11-6.
- Zachary Christopher MDa, Odion Binitie MDb, Evita Henderson-Jackson MDb, Joseph Perno MD, PhDc, Rikesh J. Makanji MDb .Langerhans cell histiocytosis of bone in an adult: A case report.Radiolo Case Rep. 2018 Apr; 13(2): 310–314. Published online 2018 Jan 28.Doi:10.1016/j.radcr.2017.11.020
- 4. Rohit Pandey1, himanshu Bhayana1, Rajesh KumaR Rajneesh1, ish KumaR dhammi1, Rehan ul-haq1, anil KumaR jain1. LANGERHANS CELL HISTIOCYTOSIS OF THE SCAPULA DIAGNOSIS & TREATMENT OPTIONS.1808-1851 on-line version ISSN 2177-014XColuna/Columnavol.16no.3Sao Paulo July/Sept.2017 dx.doi.org/10.1590/s1808-18512017161603173214
- 5. Moon TY, Lee J, Lee IS, Choi KU, Chae JM, Kim J, et al. MRI and Histopathologic Classifi- cation of Langerhans Cell Histiocytosis. Curr Med Imag Rev. 2009;5(1):14-8.
- 6. Rohit Pandey hB, Rajesh KumaR Rajneesh, ish KumaR dhammi, Rehan ul-haq, Anil KumaR Jain. LANGERHANS CELL HISTIOCYTOSIS OF THE SCAPULA DIAGNOSIS & TREATMENT OPTIONS. Coluna/Columna. 2017;16:3.
- 7. S. El Haddad LH, N. Allali and L. Chat. SCAPULA LANGERHANS CELL HISTIOCYTOSIS IN A CHILD: A CASE REPORT. Int J Adv Res. 2019;7(11):3.
- 8. Nicholson HS, Egeler RM, Nesbit ME. The epidemiology of Langerhans cell histiocytosis. Hematol Oncol Clin North Am. 1998;12:379-384.
- 9. Salotti JA, Nanduri V, Pearce MS, et al. Incidence and clinical
- 10. features of Langerhans cell histiocytosis in the UK and Ireland. Arch Dis Chil. 2009;94:376-380.
- 11. F. Plasschaert, C. Craig, R. Bell, W. G. Cole, J. S. Wunder, and B. A. Alman, "Eosinophilic granuloma," *The Journal of Bone & Joint Surgery (British Volume)*, vol. 84-B, no. 6, pp. 870–872, 2002.
- 12. Grois N, Potschger U, Prosch H, et al. Risk factors for diabetes insipidus in langerhans cell histiocytosis. Pediatr Blood Cancer. 2006;46:228-233.

- 13. Meyer JS, De Camargo B. The role of radiology in the diagnosis and follow-up of Langerhans cell histiocytosis. Hematol Oncol Clin North Am. 1998;12:307-326.
- 14. Terracciano L, Kocher T, Cathomas G, et al. Langerhans cell histiocytosis of the stomach with atypical morphological features. Pathol Int. 1999;49:553-556.
- 15. Schmitz L, Favara BE. Nosology and pathology of Langerhans cell histiocytosis. Hematol Oncol Clin North Am. 1998;12: 221-246.
- 16. A. Bezdjian, A. A. Alarfaj, N. Varma, and S. J. Daniel, "Isolated langerhans cell histiocytosis bone lesion in pediatric patients: systematic review and treatment algorithm," *Otolaryngology— Head and Neck Surgery*, vol. 153, no. 5, pp. 751–757, 2015.
- 17. Plasschaert F, Craig C, Bell R, et al. Eosinophilic granuloma: a different behaviour in children than in adults. J Bone Joint Surg Br. 2002;84:870-872.
- 18. Bertram C, Madert J, Eggers C. Eosinophilic granuloma of the cervical spine. Spine (Phila Pa 1976). 2002;27:1408-1413.
- 19. Gadner H, Heitger A, Grois N, et al. Treatment strategy for disseminated Langerhans cell histiocytosis: DAL HX-83 Study Group. Med Pediatr Oncol. 1994;23:72-80.
- 20. Ladisch S, Gadner H, Arico M, et al. LCH-I: a randomized trial of etoposide vs vinblastine in disseminated Langerhans cell histiocytosis. The Histiocyte Society. Med Pediatr Oncol. 1994;23:107-110.
- 21. Karagoz Guzey F, Bas NS, Emel E, et al. Polyostotic monosystemic calvarial and spinal langerhans' cell histiocytosis treated by surgery and chemotherapy. Pediatr Neurosurg. 2003;38:206-211.
- 22. A. A. Valenzuela and T. J. Sullivan, "Basal cell carcinoma of eyelid," in *Albert M Jacobiec's Principles and Prac*